

---

*Diffuse connective tissue disorders in HIV-infected patients*

**Anna Christoforidou, Nikolaos Galanopoulos**

**Mediterr J Rheumatol 2018;29(3):148-55**



E-ISSN: 2529-198X



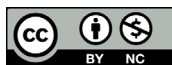

## Diffuse connective tissue disorders in HIV-infected patients

Anna Christoforidou<sup>1</sup> , Nikolaos Galanopoulos<sup>2</sup>

<sup>1</sup>Department of Haematology, <sup>2</sup>Outpatient Department of Rheumatology, University General Hospital of Alexandroupolis, Thrace, Greece

### ABSTRACT

**Background:** Human immunodeficiency virus (HIV) infection has been associated with various auto-immune disorders. **Aim:** To review the spectrum of diffuse connective tissue disorders (dCTD) in HIV-infected patients, in the context of highly active anti-retroviral therapy. **Methods:** Electronic search of the literature was performed using the terms HIV, AIDS, autoimmune, rheumatic/rheumatological, immune reconstitution inflammatory syndrome, Systemic Lupus Erythematosus, Diffuse Infiltrative Lymphocytosis Syndrome, Sjogren's syndrome, vasculitis, Behçet's disease, cryoglobulins, Henoch-Schönlein purpura, and antiphospholipid syndrome. **Results:** We reviewed the clinical manifestations, natural history and treatment of dCTDs, since the implementation of Highly Active Anti-Retroviral Therapy (HAART), and the emergence of new pathogenic mechanisms, such as the immune reconstitution inflammatory syndrome. **Conclusions:** Caution in differentiating clinical and laboratory findings of dCTDs from non-specific manifestations of acute and chronic HIV infection is warranted due to the common presentation. Patients with chronic infection and access to HAART have a normal life expectancy and dCTDs, although rare, must be correctly addressed. HAART alone or combined with immunosuppressive therapy result in favourable outcomes.

*Mediterr J Rheumatol* 2018;29(3):148-55

<https://doi.org/10.31138/mjr.29.3.148>

Article Submitted: 11/04/2018, Revised Form: 29/08/2018, Article Accepted 15/09/2018

**Keywords:** HIV, AIDS, rheumatic, Highly Active Anti-retroviral Therapy, HAART, Diffuse Infiltrative Lymphocytosis Syndrome, DILS, Lupus Erythematosus, Sjogren's syndrome, Antiphospholipid Syndrome, vasculitis, connective tissue disorders, Behçet's disease, Henoch-Schönlein purpura, cryoglobulins, Cryoglobulinemic Vasculitis, sicca, immune reconstitution inflammatory syndrome, immunosuppressant drugs.

### Corresponding author:

Anna Christoforidou  
Department of Hematology  
University Hospital of Alexandroupolis  
Area of Dragana 68100, Alexandroupolis, Greece  
Tel.: +30 2551351511  
E-mail: [annachristof@yahoo.gr](mailto:annachristof@yahoo.gr)

### ABBREVIATIONS

AD: Autoimmune diseases  
AIDS: Acquired Immune Deficiency Syndrome  
ANCA: Antineutrophil cytoplasmic autoantibody  
BD: Behçet's disease  
CTD: Connective tissue disorders  
HAART: Highly Active Anti-Retroviral Therapy  
HIV: Human immunodeficiency virus  
HIVAN: HIV-associated nephropathy  
HSP: Henoch-Schönlein Purpura

IRIS: Immune reconstitution inflammatory syndrome  
 SLE: Systemic Lupus Erythematosus  
 SLS: Sjögren-like Syndrome  
 SS: Sjögren's Syndrome

## INTRODUCTION

In patients with HIV (human immunodeficiency virus) infection, a variety of rheumatological manifestations have been reported. These complications range from myoskeletal disorders such as arthralgias/arthritis, myositis, osteonecrosis, osteoporosis, septic arthritis and osteomyelitis, to manifestations associated with connective tissue diseases.<sup>1-5</sup> Before the widespread use of HAART (Highly Active Anti-Retroviral Therapy), up to 72% of patients manifested some kind of rheumatic complications,<sup>5</sup> but in the recent literature, the incidence seems to be diminished and patterns have changed, with septic complications being the most prevalent,<sup>6</sup> along with the immune reconstitution inflammatory syndrome (IRIS).<sup>7-9</sup> In this review, we are focusing on diffuse connective tissue disorders (dCTD) only, with an emphasis on the post-HAART era. dCTDs may be diagnosed either preceding or in parallel to the HIV diagnosis, reflecting the immune system compromise. Various autoimmune diseases (AD) can also be a manifestation of IRIS, which occurs after HAART therapy, such as sarcoidosis, thyroid disease and vasculitis. In general, AD in HIV infected patients can develop by multiple mechanisms, including a direct role of the viral particles, immune complexes, molecular mimicry and the deregulation of B/T cell interaction. HAART can play a dual role: on one hand, reducing the autoimmune phenomena by restoring the immune regulation, and on the other hand, triggering the flare of a latent AD or the onset of a new one during the IRIS, mimicking a delayed hypersensitivity reaction to a foreign or self antigen. HIV infection can present with various symptoms and laboratory abnormalities that simulate dCTDs, so caution should be applied in interpreting a clinical presentation.

## METHODS

We performed an electronic literature review using the PubMed Journal database and Google Scholar. We searched for the terms: HIV, AIDS, autoimmune, rheumatic/rheumatological, immune reconstitution inflammatory syndrome, Systemic Lupus Erythematosus, Diffuse Infiltrative Lymphocytosis Syndrome, Sjogren's syndrome, vasculitis, ANCA, antineutrophil cytoplasmic antibody (ANCA)-associated vasculitides, Behçet's disease, cryoglobulins, Cryoglobulinemic Vasculitis, Henoch-Schönlein purpura, Antiphospholipid Syndrome, antiphospholipid antibodies, anticardiolipin antibodies. Review articles, clinical case studies, case series, epidemiological studies and original research articles, between the year 1985 and 02/28/2018, were selected.

## SYSTEMIC LUPUS ERYTHEMATOSUS

Systemic Lupus Erythematosus (SLE) is rare in the course of HIV patients.<sup>1-3</sup> The real incidence is difficult to be estimated since there is an overlap of symptoms between SLE and HIV infection, and some cases of SLE are missed because manifestations are attributed to the viral infection and vice versa.

Both diseases can present with fever, myalgia, arthralgia or arthritis, skin rash, neurological manifestations, renal and other organ involvement. They may also have common laboratory abnormalities like anemia, leukopenia, lymphopenia, thrombocytopenia, autoantibodies, hypergammaglobulinemia and renal impairment.<sup>10-13</sup> This association and the risk of misdiagnosis was already evident in the early period of HIV/AIDS recognition (Kopelman et al., 1988<sup>14</sup>) and provides an insight into the pathogenesis of both diseases. Although the current criteria for SLE diagnosis are highly specific, exclusion diagnosis should also be employed.

The observation that there are fewer HIV-infected patients with concomitant SLE than expected compared to the general population led to a more detailed examination of this occurrence. The mere demographic argument that HIV is more prevalent in males in contrast to SLE ceased to exist, since in sub-Saharan Africa and other parts of the world women comprise more than half of HIV-infected patients. According to Fox RA and Isenberg DA, the production of autoantibodies may be protective against HIV.<sup>15</sup> There are multiple cases of patients with pre-existing SLE in whom the disease went into remission after advanced HIV infection.<sup>15-18</sup> Some of these patients experienced a flare of the symptoms after the retroviral therapy, which might or not be associated with the increasing number of CD4+ lymphocytes and immune reconstitution.<sup>18</sup> In patients developing SLE many years after HAART, such an association cannot be asserted.<sup>19</sup> lordache et al. found 52 patients with autoimmune diseases in a HIV patient population.<sup>20</sup> Among those, 7 had been diagnosed with lupus. In 2 cases, SLE preceded HIV diagnosis; in 1 it was diagnosed simultaneously, and in the other 4, after viral elimination by HAART. Mean CD4 count at the time of SLE diagnosis was 369/mm,<sup>3</sup> and most of them required immunosuppressive therapy. Modi et al. identified 13 patients from South Africa with concurrent SLE and HIV infection. In 6 of them, the diseases were diagnosed at the same time; 5 had pre-existing SLE, and in 2 of them, lupus developed at 30 and 35 months after HAART therapy.<sup>18</sup> ANA titers ranged from 1:640 to 1:3200. A possible drug-induced lupus erythematosus was recently reported in a patient receiving a combination of emtricitabine, rilpivirine, and tenofovir disoproxil fumarate.<sup>21</sup> Rheumatic symptoms improved after cessation of antiretroviral therapy but re-appeared after it was restarted along with increasing anti-dsDNA titers.

Up to 30% of HIV-infected patients present with renal manifestations. The proportion of lupus-like glomerulone-

phritis is low. Chang et al. studied 4 patients with concurrent SLE and HIV and reviewed 7 literature reported cases. Half of them had perinatal infection and displayed all classes of lupus nephritis, as well as HIV-associated nephropathy (HIVAN).<sup>10</sup> Lupus-like nephritis arises either isolated or in the context of systemic lupus disease. Zhang et al. found lupus-like syndromes in 10 out of 98 Chinese HIV patients.<sup>7</sup> Five of them had renal involvement. In a French study, out of 60 HIV infected patients who underwent renal biopsy, 10 were found to have lupus-like glomerulonephritis.<sup>22</sup> In another series, 14 patients with lupus-like glomerulonephritis were found among 77 renal specimens from HIV patients.<sup>23</sup> Ten of them developed end-stage renal disease, and most had proteinuria in the range of nephrotic syndrome. Corticosteroids and mofetil are useful in the treatment of lupus nephritis in these patients.<sup>13</sup>

Mostly, renal disease in HIV stems from systemic inflammation and direct cytotoxicity<sup>24</sup> and presents as rapidly deteriorating renal failure (HIVAN), especially in black African and Afro-Caribbean patients, late in the course of the disease.<sup>25</sup> Histology reveals collapsing focal segmental glomerulosclerosis (FSGS) and highly active retroviral therapy can result in a full restoration of renal function. As a result, HIVAN is presently declining while other causes of renal disease are increasing, such as therapy-related nephrotoxicity and aging. Many studies show that HIV patients display a high frequency of autoantibodies compared to the general population. ANA (antinuclear antibodies) are identified in 17-33% of HIV patients,<sup>26-28</sup> but in lower titles than SLE and rarely with dsDNA positivity.<sup>14,27,29</sup> On the other hand, there are patients with SLE who have lost dsDNA positivity after a HIV infection.<sup>14,15</sup> Other commonly presenting antibodies are anticardiolipin antibodies and ANCA. The autoantibodies seem to correlate with reduced number of CD4 lymphocytes, but not with hypergammaglobulinemia; the latter being an extremely common finding in HIV patients, both untreated and treated.<sup>27,28</sup>

The biggest clinical challenge is to reach a definite diagnosis of lupus syndrome in a HIV patient who already has non-specific auto-antibodies, because the patient may need immunosuppressive therapy. On the other hand, a pseudo-SLE diagnosis in a patient with undiagnosed HIV infection can be fatal, as the viral infection will progress under immunosuppressive treatment.<sup>30</sup> SLE diagnosis is generally supported by the presence of anti-dsDNA antibodies, the hypocomplementemia or the histologically proven lupus nephritis.

Inversely, investigation for HIV infection should proceed cautiously in SLE patients, due to cross-reactivity and the possibility of false positive anti-HIV antibodies by ELISA.<sup>31</sup> More specific assays like western blot, immunofluorescence assay and PCR (Polymerase Chain Reaction) should be employed. In patients with recurrent opportunistic infections, suspicion should prompt a HIV investigation, even though the co-existence of these two diseases is very rare.

## SJOGREN-LIKE SYNDROME

In recent years, Sjögren's syndrome (SS) has become a rare occurrence in HIV patients,<sup>4,9</sup> but it used to be a classic presentation of the diffuse infiltrative lymphocytosis syndrome (DILS). DILS is a clinicopathologic entity associated with untreated or poorly controlled HIV infection, described first by Solal-Celigny et al. in 1985.<sup>32</sup> It is now considered a rare syndrome that develops in certain HIV patients who respond to infection by CD8+ lymphocytosis, with CD8 positive T-lymphocytes infiltrating various organs, especially the salivary glands. Sicca symptoms, both xerophthalmia (dry eyes) and xerostomia (dry mouth), with or without parotid gland swelling, are frequently part of DILS, and the whole presentation resembles that of SS.<sup>33</sup> DILS can also affect extraglandular tissues, in contrast to SS. AIDS diagnosis belongs in the exclusion criteria for primary SS (American College of Rheumatology/European League Against Rheumatism 2016 classification criteria).<sup>34</sup>

In a 2003 Greek study, by Panayiotakopoulos et al., the incidence of SLS dropped from 7.8% in the pre-HAART era to 1.5% post-HAART, which is actually lower than in the general population, meaning that compliance to therapy practically eliminated SLS.<sup>35</sup> These patients, even though they reported symptoms of xerophthalmia, tested negative in Rose-Bengal staining test, had positive parotid scans, but only 2 out of 17 had histologically proven SLS. Primary therapy for SLS is the HIV infection control. **Table 1** describes the differences between SS and DILS.

## VASCULITIDES

Chronic viral infections have long been associated with vasculitides. The incidence of vasculitis in HIV patients is estimated at less than 1%.<sup>36</sup> Pathogenesis is associated with direct endothelial cell damage, cell-mediated toxicity, immune complexes or autoantibodies. A wide range of vasculitides affecting large, medium and small vessels have been described in HIV-infected patients, from those triggered by opportunistic infections to non-specific vasculitis.<sup>36</sup> In many cases viral eradication is beneficial for the autoimmune disease. Lordache et al. found 4 patients with Takayasu arteritis, 3 with Henoch-Schönlein purpura, 2 with periarteritis nodosa, 1 with cutaneous vasculitis and 1 with granulomatosis with polyangiitis among 52 studied subjects.<sup>20</sup> Seven of them needed immunosuppressive treatment. Zhang et al. reported 20 cases of various vasculitides among 98 consecutive HIV patients between 1999-2006.<sup>7</sup> Many of them had a hepatitis C virus (HCV) co-infection. Kawasaki-like syndromes have been reported in HIV patients.<sup>37</sup> A case of immune restoration cerebral vasculitis, not responding to combined immunosuppressive treatment, but eventually responding to the monoclonal anti-CD25 antibody daclizumab has been described.<sup>38</sup>

**Table 1.** Differences between SS and DILS.

	SS	DILS
Demographic	Middle aged/elderly women	Young men
Sicca symptoms	+	+
Anti-SSA/Ro,anti-SSB/La	+	-
Schirmer's test, BUT test	+	+
Rose Bengal staining	+	-
Positive parotid gland scanning	+	+
Typical salivary gland biopsy	+	-
Lymphocytic infiltrates	CD4	CD8

#### *Antineutrophil cytoplasmic autoantibody - associated systemic vasculitis*

ANCA-associated systemic vasculitis (AASV) is characterized by the necrotizing inflammation of small blood vessels with paucity of immune deposits. Suspicion of AASV should be raised in patients presenting with multi-organ disease such as renal, skin, pulmonary or neurologic manifestations.

ANCAs are frequently found in HIV patients by indirect immunofluorescence (13-42%), but less often by ELISA assays<sup>27,39</sup> and they are rarely associated with a rheumatic disease.<sup>39,40</sup> TNF-alpha produced by monocyte-macrophages of HIV-infected patients induces antigens like PR3 and MPO and could explain the development of autoantibodies.

An African patient with MPO-ANCA associated pauci-immune glomerulonephritis responding to steroid and rituximab treatment has been reported.<sup>41</sup> Churg-Strauss syndrome was described as the initial HIV presentation in a young woman.<sup>42</sup> In 1 patient with AIDS and AASV the histological examination of lymph nodes revealed EBV positive staining (EBER1), suggesting an etiopathogenic role.<sup>43</sup> An interesting case of lung disease resembling granulomatosis with polyangiitis (Wegener's), in a patient which was later found to be HIV positive, provides an insight into the correct evaluation of cANCA positivity.<sup>44</sup> When the clinical manifestations are severe, as in central nervous system vasculitis, immunosuppressive therapy has to be applied, although it may jeopardize the clinical course of the viral-infected patient.

#### *Cryoglobulinemia*

Cryoglobulins, especially in patients co-infected with HCV have been reported in HIV patients.<sup>39,45-47</sup> Bonnet et al. detected cryoglobulins in 17% of HIV patients and in 42% of those co-infected with HCV.<sup>39</sup> Mixed cryoglobulinemia was reported in 11 patients with both HCV and HIV, who did not respond to HIV antiviral therapy but responded to either anti-HCV treatment or cortico-

steroids.<sup>45</sup> Kordossis et al. studied 87 consecutive HIV infected patients for a median of 34 months and showed that mixed cryoglobulinemia was an independent predictor of death, neoplasia or B-cell lymphoproliferative diseases.<sup>48</sup>

#### *Henoch-Schönlein purpura*

The Henoch-Schönlein purpura (HSP) is an IgA-mediated small vessel vasculitis presenting with lower extremities' palpable purpura, nephritis, arthritis and gastrointestinal disease. Few patients with HIV and HSP have been reported.<sup>7, 49-54</sup> Most patients were far from antiretroviral therapy (either untreated or interrupted) with low CD4 T-cell counts and had mild or prominent proteinuria with renal impairment along with various combinations of purpuric rash, arthralgia and gastrointestinal symptoms. Most patients responded to corticosteroids and antiretroviral therapy, but in some cases, plasma exchange was needed.<sup>50,52</sup> In some patients a simultaneous infection with another viral agent like CMV<sup>50</sup> or HBV<sup>55</sup> was detected.

A distinct form of IgA nephropathy in HIV patients, that is associated with immune complexes composed of IgA idiotype antibodies and anti-HIV antibodies, has been described.<sup>55,56</sup> Patients with HIV often have immune activation with elevated serum IgA and circulating immune complexes which can be related to the pathogenesis of IgA nephropathy; the virus itself may have a direct effect on the vascular endothelium.<sup>49,57</sup> Most reported cases of HIV-associated IgA vasculitis/nephropathy originated in Asia.

#### *Adamantiades-Behçet's disease*

Behçet's disease (BD) is an autoimmune multisystem disease that presents with recurrent oral aphthae, uveitis, skin lesions and painful genital ulcers.<sup>58</sup> The cause of BD is unknown, but infectious agents either viral (herpes simplex virus and parvovirus B19) or bacterial (streptococcus, helicobacter pylori) and genetic factors (HLA-B51) play a role in its development.<sup>59</sup> The underlying pathology is blood vessel inflammation with CD4+ T-cell and

neutrophilic infiltrates and occasionally thrombosis due to excess thrombin formation.<sup>60</sup> All sizes of blood vessels and both arterial and venous sides of circulation can be affected. Treatment varies according to organ involvement and severity of symptoms and includes nonsteroidal anti-inflammatory drugs, colchicine, corticosteroids, azathioprine, thalidomide, etc.

Several cases have been reported in relation to HIV infection.<sup>7,61-69</sup> In general, patients respond to HAART alone<sup>63,64</sup> or in conjunction with drugs commonly used in the treatment of BD. A patient reported by Siddiqui et al. had recurrent symptoms under HAART and intestinal bleeding that required a colectomy. The patient eventually responded to colchicine, although non-compliance with antiretroviral therapy is mentioned.<sup>68</sup> In another case, a patient had a multisystem disease that responded partially to HAART and hydroxychloroquine plus colchicine, but later developed IgA nephropathy requiring immunosuppressive therapy.<sup>65</sup> BD was found in 15% of a cohort of 98 Chinese HIV patients, mostly not under HAART.<sup>7</sup> HIV infection itself can cause some of the classical BD symptoms like orogenital ulcers, uveitis or folliculitis. The study of the various cases reveals that BD symptoms appear in patients with poor disease control, so the HIV virus must have a direct pathogenic role in the BD vasculitis. Additionally, opportunistic infections may also contribute, as well as intravenous drug use and genetic predisposition.<sup>7,65</sup> Clinicians are advised to use the diagnostic criteria proposed by the International Study Group for Behçet's Disease and if possible the detection of HLA-B51 in order to reach a correct diagnosis.<sup>58</sup>

#### *Cerebral vasculopathy with aneurysm formation*

Cerebral vasculopathy with aneurysm formation is a rare condition mostly found in HIV-infected children and occasionally young adults who present with ischemic or hemorrhagic stroke. The pathophysiology is unknown and a direct virus toxicity of either HIV or varicella-zoster virus has been implicated. It spares the small arteries and affects the Willis circle arteries in severe immunocompromised patients. Angiography shows diffuse fusiform aneurysms. Therapeutically, an adequate viral control with anti-retroviral therapy is warranted, whereas corticosteroids have an undefined role.<sup>70</sup>

#### **ANTIPHOSPHOLIPID SYNDROME**

Antiphospholipid syndrome (APS) is an autoimmune disease that presents with thrombotic or obstetric complications and less frequently with cytopenias (mainly thrombocytopenia) in association with non-temporary, high-titer antiphospholipid antibodies (APLAs) and/or lupus anticoagulant activity in the sera of affected patients. In these patients, APLAs display specificity for a neoepitope comprising of a complex between the beta2-GPI, a lipid-binding coagulation inhibitor, and cellular membrane phos-

pholipids, thus having a direct role in thrombosis.<sup>71</sup> Many viral, bacterial and parasitic infections are associated with temporary development of non-clinically significant anti-cardiolipin antibodies (aCLs).<sup>72</sup> These aCLs are not specific for  $\beta_2$ GPI, but are directed against cellular membrane lipids, so they display no thrombotic potential.<sup>72</sup>

Anticardiolipin antibodies and anti-beta2 GPI antibodies are often detected in HIV-infected patients, but rarely cause symptoms of the APS.<sup>73-76</sup> Their incidence is up to 50%, correlates with the viral load and the degree of immune system activation and has diminished in the HAART era.<sup>73</sup> They may be driven by increased cellular lipid oxidation.<sup>77</sup> A 2009 French review found aCLs in 50% of HIV patients, but only 5.6% with anti-b2GPI, in contrast with a Brazilian study, in which an anti-b2GPI positivity (primarily of the IgA isotype) was found in 33% of the studied patients.<sup>74,75</sup> Similarly, Petrovas et al. found anti-beta2 GPI in 5% of their study population, all without features of APS.<sup>77</sup> Lupus anticoagulants (LACs) are also detected in AIDS patients albeit at a lower rate (3% in a 2009 Nigerian study, with no APS manifestation).<sup>78</sup>

In a 2004 review, 17% of patients with infection-associated APS had HIV infection.<sup>72</sup> Galrão et al. found 44% of HIV patients with at least one type of antiphospholipid antibody, but only 13% with an APS manifestation.<sup>74</sup> Iordache et al. identified 4 patients with APS among 52 subjects with HIV-associated ADs.<sup>79</sup> Several case reports are found in the literature with various APS manifestations, such as pulmonary embolism,<sup>80</sup> deep or superficial vein thrombosis,<sup>81</sup> arterial thrombosis,<sup>74,82</sup> cutaneous manifestations.<sup>82,83</sup> Avascular bone necrosis has been described in a number of patients and seems to be a unique HIV/APS feature.<sup>82,84</sup> Although HIV infection increases the risk of miscarriage we did not find any case report with APS-associated obstetric complications in infected women. Management of APS depends on the symptoms and consists basically of anticoagulant therapy. In cases of autoimmune cytopenias or catastrophic APS, immunosuppressive therapy has also been incorporated.

#### **CONCLUSIONS**

The increased occurrence of rheumatic disorders in patients infected with HIV has been attributed to various characteristics of the virus itself, as well as the disruption of immune system regulation and the reaction to acute and chronic infection and to highly active retroviral therapy. These mechanisms include direct viral cytotoxicity, molecular mimicry, activation of B lymphocytes with production of autoantibodies especially in case of triggering opportunistic infections, disruption of the normal Th1 and Th2 balance, increased cytotoxic T-cell response and the immune reconstitution inflammatory syndrome.<sup>1,4</sup> The natural history of the disease has been altered dramatically by the implementation of protease inhibitor-based

antiretroviral therapy in 1996. The reduction in disease mortality and morbidity lead to the emergence of a new spectrum of autoimmune disorders. For some of them, HAART is a sufficient management, while in more severe cases immunosuppressive therapy is warranted. Caution is recommended in interpreting clinical and laboratory findings and discriminating actual rheumatological disorders from non-specific manifestations of acute and chronic HIV infection.

### CONFLICT OF INTEREST

The authors declare no conflict of interest.

### DISCLAIMER

No part of this article, including ideas and graphics, are copied or published elsewhere.

### REFERENCES

- Viot E, Duclos A, Adelaide L, Mialhes P, Hot A, Ferry T, et al. Autoimmune diseases and HIV infection: A cross-sectional study. *Medicine* 2017;96:e5769. <https://doi.org/10.1097/MD.0000000000005769>. PMID: 28121924
- Yao Q, Frank M, Glynn M, Altman R D. Rheumatic manifestations in HIV-1 infected in-patients and literature review. *Clin Exp Rheumatol* 2008;26:799-806. PMID: 19032811
- Kole A K, Roy R, Kole D C. Musculoskeletal and rheumatological disorders in HIV infection: Experience in a tertiary referral center. *Indian J Sex Transm Dis* 2013;34:107-12. <https://doi.org/10.4103/0253-7184.120542>. PMID: 24339461
- Yen Y F, Chuang P H, Jen I A, Chen M, Lan Y C, Liu Y L, et al. Incidence of autoimmune diseases in a nationwide HIV/AIDS patient cohort in Taiwan, 2000-2012. *Ann Rheum Dis* 2017;76:661-5. <https://doi.org/10.1136/annrheumdis-2016-209815>. PMID: 27590658
- Berman A, Espinoza L R, Diaz J D, Aguilar J L, Rolando T, Vasey F B, et al. Rheumatic manifestations of human immunodeficiency virus infection. *Am J Med* 1988;85:59-64. PMID: 3260453
- Marquez J, Restrepo C S, Candia L, Berman A, Espinoza L R. Human immunodeficiency virus-associated rheumatic disorders in the HAART era. *J Rheumatol* 2004;31:741-6. [PMID: 15088301]
- Zhang X, Li H, Li T, Zhang F, Han Y. Distinctive rheumatic manifestations in 98 patients with human immunodeficiency virus infection in China. *J Rheumatol* 2007;34:1760-4. [PMID: 17659750]
- Calabrese L H, Kirchner E, Shrestha R. Rheumatic complications of human immunodeficiency virus infection in the era of highly active antiretroviral therapy: emergence of a new syndrome of immune reconstitution and changing patterns of disease. *Semin Arthritis Rheum* 2005;35:166-74. <https://doi.org/10.1016/j.semarthrit.2005.03.007> [PMID: 16325657]
- Yang J J, Tsai M S, Sun H Y, Hsieh S M, Chen M Y, Sheng W H, et al. Autoimmune diseases-related arthritis in HIV-infected patients in the era of highly active antiretroviral therapy. *J Microbiol Immunol Infect* 2015;48:130-6. <https://doi.org/10.1016/j.jmii.2013.08.002> [PMID: 24064287]
- Chang B G, Markowitz G S, Seshan S V, Seigle R L, D'Agati V D. Renal manifestations of concurrent systemic lupus erythematosus and HIV infection. *Am J Kidney Dis* 1999;33:441-9. [PMID: 10070907]
- Daikh B E, Holyst M M. Lupus-specific autoantibodies in concomitant human immunodeficiency virus and systemic lupus erythematosus: case report and literature review. *Semin Arthritis Rheum* 2001;30:418-25. <https://doi.org/10.1053/sarh.2001.23149> [PMID: 11404825]
- Lopez-Lopez L, Gonzalez A, Vila L M. Long-term membranous glomerulonephritis as the presenting manifestation of systemic lupus erythematosus in a patient with human immunodeficiency virus infection. *Lupus* 2012;21:900-4. <https://doi.org/10.1177/0961203311434106> [PMID: 22249649]
- Gindea S, Schwartzman J, Herlitz L C, Rosenberg M, Abadi J, Puterman C. Proliferative glomerulonephritis in lupus patients with human immunodeficiency virus infection: a difficult clinical challenge. *Semin Arthritis Rheum* 2010;40:201-9. <https://doi.org/10.1016/j.semarthrit.2009.12.001> [PMID: 20132967]
- Kopelman R G, Zolla-Pazner S. Association of human immunodeficiency virus infection and autoimmune phenomena. *Am J Med* 1988;84:82-8. [PMID: 3257353]
- Fox R A, Isenberg D A. Human immunodeficiency virus infection in systemic lupus erythematosus. *Arthritis Rheum* 1997;40:1168-72. [PMID: 9182929]
- Colon M, Martinez D E. Clinical remission of systemic lupus erythematosus after human immunodeficiency virus infection. *P R Health Sci J* 2007;26:79-81.
- Byrd V M, Sergent J S. Suppression of systemic lupus erythematosus by the human immunodeficiency virus. *J Rheumatol* 1996;23:1295-6. [PMID: 8823711]
- Mody G M, Patel N, Budhoo A, Dubula T. Concomitant systemic lupus erythematosus and HIV: case series and literature review. *Semin Arthritis Rheum* 2014;44:186-94. <https://doi.org/10.1016/j.semarthrit.2014.05.009> [PMID: 24913962]
- Jakez-Ocampo J, Carrillo-Maravilla E, Richaud-Patin Y, Soto-Vega E, Atisha-Fregoso Y, Llorente L. An unusual multiplex systemic lupus erythematosus family with high prevalence of nephropathy, late-onset disease, and one member with disease-onset post-HIV therapy. *J Clin Rheumatol* 2008;14:34-7. <https://doi.org/10.1097/RHU.0b013e3181639abe> [PMID: 18431097]
- lordache L, Launay O, Bouchaud O, Jeantils V, Goujard C, Boue F, et al. Autoimmune diseases in HIV-infected patients: 52 cases and literature review. *Autoimmun Rev* 2014;13:850-7. <https://doi.org/10.1016/j.autrev.2014.04.005> [PMID: 24747058]
- Mantis J, Bhavsar R, Abrudescu A. Drug-Induced Lupus Erythematosus Associated with Antiretroviral Therapy in a Patient with Human Immunodeficiency Virus: A Case Report. *Cureus* 2017;9:e1661. <https://doi.org/10.7759/cureus.1661> [PMID: 29147636]
- Nochy D, Glotz D, Dosquet P, Pruna A, Guettier C, Weiss L, et al. Renal disease associated with HIV infection: a multicentric study of 60 patients from Paris hospitals. *Nephrol Dial Transplant* 1993;8:111-9. [PMID: 8381928]
- Haas M, Kaul S, Eustace J A. HIV-associated immune complex glomerulonephritis with "lupus-like" features: a clinicopathologic study of 14 cases. *Kidney Int* 2005;67:1381-90. <https://doi.org/10.1111/j.1523-1755.2005.00215.x> [PMID: 15780090]
- Gupta S K, Kitch D, Tierney C, Melbourne K, Ha B, McComsey G A, et al. Markers of renal disease and function are associated with systemic inflammation in HIV infection. *HIV Med* 2015;16:591-8. <https://doi.org/10.1111/hiv.12268> [PMID: 25990642]
- Hamid C K, Hameed R A, Khaliq B I, Manzoor R, Hamid C Q. HIV Associated Lupus Like Nephropathy. *Ethiop J Health Sci* 2014;24:277-83. [PMID: 25183936]
- Savige J A, Chang L, Horn S, Crowe S M. Anti-Nuclear, Anti-Neutrophil Cytoplasmic and Anti-Glomerular Basement Membrane Antibodies in HIV-Infected Individuals. *Autoimmunity* 1994;18:205-11. [PMID: 7858105]
- lordache L, Bengoufa D, Taulera O, Rami A, Lascoux-Combe C, Day N, et al. Nonorgan-specific autoantibodies in HIV-infected patients in the HAART era. *Medicine* 2017;96:e6230. <https://doi.org/10.1097/MD.0000000000006230> [PMID: 28272216]
- Massabki P S, Accetturi C, Nishie I A, da Silva N P, Sato E I, Andrade L E C. Clinical implications of autoantibodies in HIV infection. *AIDS* 1997;11:1845-50. [PMID: 9412703]
- Medina-Rodriguez F, Guzman C, Jara L J, Hermida C, Alboukrek D, Cervera H, et al. Rheumatic manifestations in human immu-

- nodeficiency virus positive and negative individuals: a study of 2 populations with similar risk factors. *J Rheumatol* 1993;20:1880-4. [PMID: 8308773]
30. Ochi S, Kato S, Nakamura-Uchiyama F, Ohnishi K, Saito Y. Pseudo-SLE by human immunodeficiency virus infection. *Mod Rheumatol* 2017;27:533-5. [https://doi.org/10.3109/14397595.2014.997822] [PMID: 25529030]
  31. Jian L, Liang W, Zhang Y, Li L, Mei Y, Tan R, et al. Systemic lupus erythematosus patient with false positive results of antibody to HIV: A case report and a comprehensive literature review. *Technol Health Care* 2015;23 Suppl 1:S99-S103. [https://doi.org/10.3233/thc-150938] [PMID: 26410337]
  32. Solal-Celigny P, Couderc L J, Herman D, Herve P, Schaffar-De-shayes L, Brun-Vezinet F, et al. Lymphoid interstitial pneumonitis in acquired immunodeficiency syndrome-related complex. *Am Rev Respir Dis* 1985;131:956-60. [https://doi.org/10.1164/arrd.1985.131.6.956] [PMID: 2988387]
  33. Basu D, Williams F M, Ahn C W, Reveille J D. Changing spectrum of the diffuse infiltrative lymphocytosis syndrome. *Arthritis Rheum* 2006;55:466-72. [https://doi.org/10.1002/art.21980] [PMID: 16739215]
  34. Shiboski C H, Shiboski S C, Seror R, Criswell L A, Labetoulle M, Lietman T M, et al. 2016 American College of Rheumatology/European League Against Rheumatism classification criteria for primary Sjogren's syndrome: A consensus and data-driven methodology involving three international patient cohorts. *Ann Rheum Dis* 2017;76:9-16. [https://doi.org/10.1136/annrheumdis-2016-210571] [PMID: 27789466]
  35. Panayiotakopoulos G D, Aroni K, Kyriaki D, Paikos S, Vouyioukas N, Vlachos A, et al. Paucity of Sjogren-like syndrome in a cohort of HIV-1-positive patients in the HAART era. Part II. *Rheumatology* 2003;42:1164-7. [https://doi.org/10.1093/rheumatology/keg316] [PMID: 12777641]
  36. Guillevin L. Vasculitides in the context of HIV infection. *AIDS* 2008;22 Suppl 3:S27-33. [https://doi.org/10.1097/01.aids.0000327513.53255.17] [PMID: 18845919]
  37. Johnson R M, Barbarini G, Barbaro G. Kawasaki-like syndromes and other vasculitic syndromes in HIV-infected patients. *AIDS* 2003;17:S77-S82. [PMID: 12870534]
  38. Nieuwhof C M G, Damoiseaux J, Tervaert J W C. Successful treatment of cerebral vasculitis in an HIV-positive patient with anti-CD25 treatment. *Ann Rheum Dis* 2006;65:1677-8. [https://doi.org/10.1136/ard.2005.044867] [PMID: 17105864]
  39. Bonnet F, Pineau J J, Taupin J L, Feyler A, Bonarek M, de Witte S, et al. Prevalence of cryoglobulinemia and serological markers of autoimmunity in human immunodeficiency virus infected individuals: a cross-sectional study of 97 patients. *J Rheumatol* 2003;30:2005-10. [PMID: 12966606]
  40. Cornely O A, Hauschild S, Weise C, Csernok E, Gross W L, Salzberger B, et al. Seroprevalence and disease association of antineutrophil cytoplasmic autoantibodies and antigens in HIV infection. *Infection* 1999;27:92-6. [PMID: 10219637]
  41. Evans R, Gueret-Wardle A, Edwards S, Salama A. ANCA-associated vasculitis and pauci-immune glomerulonephritis in HIV disease. *BMJ Case Rep* 2014;2014. [https://doi.org/10.1136/bcr-2013-202423] [PMID: 24692374]
  42. Nguyen H, Ferentz K, Patel A, Le C. Churg-Strauss syndrome associated with HIV infection. *J Am Board Fam* 2005;18:140-2. [PMID: 15798143]
  43. Mirsaedi M, Syed F, Jaffe E S. Antineutrophil Cytoplasmic Autoantibody Associated Systemic Vasculitis Is Associated with Epstein - Barr virus in the Setting of HIV Infection. *Infect Dis Clin Pract (Baltim Md)* 2013;21:50-3. [https://doi.org/10.1097%2FIPC.0b013e3182601ea1] [PMID: 23483275]
  44. Mohapatra P R, Khanduri S, Dutt N, Sharma P, Janmeja A K. Diagnostic dilemma of antineutrophil cytoplasmic antibody seropositivity in human immunodeficiency virus infection. *Indian J Chest Dis Allied Sci* 2011;53:55-7. [PMID: 21446226]
  45. Saadoun D, Aaron L, Resche-Rigon M, Pialoux G, Piette J C, Cacoub P. Cryoglobulinaemia vasculitis in patients coinfecting with HIV and hepatitis C virus. *AIDS* 2006;20:871-7. [https://doi.org/10.1097/01.aids.0000218551.62210.b5] [PMID: 16549971]
  46. Ramos-Casals M, Forns X, Brito-Zeron P, Vargas A, Ruiz M, Laguno M, et al. Cryoglobulinaemia associated with hepatitis C virus: influence of HCV genotypes, HCV-RNA viraemia and HIV coinfection. *J Viral Hepatitis* 2007;14:736-42. [https://doi.org/10.1111/j.1365-2893.2007.00866.x] [PMID: 17875009]
  47. Castillo J R, Kirchner E, Farver C, Calabrese L H. Cryoglobulinemic vasculitis and lymphocytic interstitial pneumonitis in a person with HIV infection. *AIDS Red* 2005;15:252-5. [PMID: 15900636]
  48. Kordossis T, Sipsas N V, Kontos A, Dafni U, Moutsopoulos H M. Mixed cryoglobulinemia is associated with increased risk for death, or neoplasia in HIV-1 infection. *Eur J Clin Invest* 2001;31:1078-82. [PMID: 11903495]
  49. Bunupuradah T, Puthanakit T, Pancharoen C, Butterworth O, Phanuphak P, Ananworanich J. Henoch-Schonlein purpura and thrombocytopenia after planned antiretroviral treatment interruption in a Thai girl with HIV infection. *Int J Infect Dis* 2009;13:e31-3. [https://doi.org/10.1016/j.ijid.2008.05.1225] [PMID: 18693123]
  50. Zaid M, Tan K, Smitasin N, Tambyah P A, Archuleta S. Henoch-Schonlein purpura associated with adult human immunodeficiency virus infection: case report and review of the literature. *Ann Acad Med* 2013;42:358-60. [PMID: 23949267]
  51. Isnard C, Fardet L, Duriez P, Morin C, Riviere S, Meynard J L, et al. [Henoch-Schonlein purpura-like vasculitis revealing HIV infection] (Article in French). *Med Mal Infect* 2016;46:322-5. [https://doi.org/10.1016/j.medmal.2016.02.005] [PMID: 27039067]
  52. Hidaka H, Okada T, Matsumoto H, Yoshino M, Nagaoka Y, Takeguchi F, et al. [Henoch-Schonlein purpura nephritis in a patient infected with the human immunodeficiency virus] (Article in Japanese). *Nihon Jinzo Gakkai Shi* 2003;45:387-92. [PMID: 12806977]
  53. De Paoli M C, Moretti D, Scolari Pasinato C M, Buncuga M G. [Henoch-Schonlein purpura in a cocaine consumer man with HIV infection and ANCA-p positivity] (Article in Spanish). *Medicina* 2016;76:245-8. [PMID: 27576285]
  54. Sugimoto T, Tsuda A, Kito K, Uzu T, Kashiwagi A. Henoch-Schonlein purpura in a patient with human immunodeficiency virus infection. *Rheumatol Int* 2008;28:615-6. [https://doi.org/10.1007/s00296-007-0492-5] [PMID: 18038136]
  55. Cohen A H. Human immunodeficiency virus and IgA nephropathy. *Nephrology* 1997;3:51-3. [https://doi.org/10.1111/j.1440-1797.1997.tb00189.x]
  56. Kimmel P L, Phillips T M, Ferreira-Centeno A, Farkas-Szalasi T, Abraham A A, Garrett C T. Idiopathic IgA Nephropathy in Patients with Human Immunodeficiency Virus Infection. *N Engl J Med* 1992;327:702-6. [https://doi.org/10.1056/NEJM199209033271006] [PMID: 1495523]
  57. Saito A, Okiyama N, Maruyama H, Fujimoto M. Immunoglobulin A vasculitis associated with HIV infection. *J Dermatol* 2016;43:444-5. [https://doi.org/10.1111/1346-8138.13222] [PMID: 26662730]
  58. Criteria for diagnosis of Behcet's disease. International Study Group for Behcet's Disease. *Lancet (London, England)* 1990;335:1078-80. [PMID: 1970380]
  59. de Menthon M, Lavalley M P, Maldini C, Guillevin L, Mahr A. HLA-B51/B5 and the Risk of Behçet's Disease: A Systematic Review and Meta-Analysis of Case-Control Genetic Association Studies. *Arthritis Rheum* 2009;61:10.1002/art.24642. [https://doi.org/10.1002/art.24642] [PMID: 19790126]
  60. Kiraz S, Ertenli I, Ozturk M A, Haznedaroglu IC, Celik I, Calguneri M. Pathological haemostasis and "prothrombotic state" in Behcet's disease. *Thromb Res* 2002;105:125-33. [PMID: 11958802]
  61. Buskila D, Gladman D D, Gilmore J, Salit I E. Behcet's disease in a patient with immunodeficiency virus infection. *Ann Rheum Dis* 1991;50:115-6. [PMID: 1998386]
  62. Gomez-Puerta J A, Espinosa G, Miro JM, Sued O, Llibre J M, Cervera R, et al. Behcet's disease in an HIV-1-infected patient treated with highly active antiretroviral therapy. *Isr Med Assoc J* 2006;8:513-4. [PMID: 16889175]



63. Cicalini S, Gigli B, Palmieri F, Boumis E, Froio N, Petrosillo N. Remission of Behçet's disease and keratoconjunctivitis sicca in an HIV-infected patient treated with HAART. *Int J STD AIDS* 2004;15:139-40. [https://doi.org/10.1258/095646204322764352] [PMID: 15006078]
64. Mahajan V K, Sharma N L, Sharma V C, Sharma R C, Sarin S. Behçet's disease with HIV infection: response to antiretroviral therapy. *Indian J Dermatol Venereol Leprol* 2005;71:276-8. [PMID: 16394440]
65. Roscoe C, Kinney R, Gilles R, Blue S. Behçet's disease diagnosed after acute HIV infection: viral replication activating underlying autoimmunity? *Int J STD AIDS* 2015;26:432-5. [https://doi.org/10.1177/0956462414539667] [PMID: 24912539]
66. Olivé A, Fuente M J, Veny A, Romeu J. Vasculitis and oral and genital ulcers: Behçet's syndrome or HIV infection? *Clin Exp Rheumatol* 1999;17:124. [PMID: 10084048]
67. Marih L, Sodqi M, Marhoum El Filali K, Chakib A. [Behçet's disease revealed by deep vein thrombosis in an HIV-1-infected patient] (Article in French). *J Mal Vasc* 2012;37:320-2. [https://doi.org/10.1016/j.jmv.2012.08.002] [PMID: 23068309]
68. Siddiqui B, Fernandes D, Chaucer B, Chevenon M, Nandi M, Saverimuttu J, et al. Behçet's disease in acquired immune deficiency syndrome. *IDCases* 2016;3:3-4. [https://doi.org/10.1016/j.idcr.2015.11.003] [PMID: 26793479]
69. Mercie P, Viallard J F, Cipriano C, Tchamgoue S, Leng B, Pellegrin J L. Aphthous stomatitis in a patient with Behçet's disease and HIV was associated with an increased HIV load. *Clin Exp Rheumatol* 2002;20:S54. [PMID: 12371637]
70. Goldstein D A, Timponi J, Cupps T R. HIV-associated intracranial aneurysmal vasculopathy in adults. *J Rheumatol* 2010;37:226-33. [https://doi.org/10.3899/jrheum.090643] [PMID: 20008918]
71. McNeil H P, Simpson R J, Chesterman C N, Krilis S A. Anti-phospholipid antibodies are directed against a complex antigen that includes a lipid-binding inhibitor of coagulation: beta 2-glycoprotein I (apolipoprotein H). *Proc Natl Acad Sci U S A* 1990;87:4120-4. [PMID: 2349221]
72. Cervera R, Asherson R, Acevedo M, Gomez-Puerta J, Espinosa G, de la Red G, et al. Antiphospholipid syndrome associated with infections: clinical and microbiological characteristics of 100 patients. *Ann Rheum Dis* 2004;63:1312-7. [https://doi.org/10.1136/ard.2003.014175] [PMID: 15361392]
73. Martinez V, Diemert M C, Braibant M, Potard V, Charuel J L, Barin F, et al. Anticardiolipin antibodies in HIV infection are independently associated with antibodies to the membrane proximal external region of gp41 and with cell-associated HIV DNA and immune activation. *Clin Infect Dis* 2009;48:123-32. [https://doi.org/10.1086/595013] [PMID: 19035778]
74. Galrao L, Brites C, Atta M L, Atta A, Lima I, Gonzalez F, et al. Antiphospholipid antibodies in HIV-positive patients. *Clin Rheumatol* 2007;26:1825-30. [https://doi.org/10.1007/s10067-007-0581-6] [PMID: 17332976]
75. Sene D, Piette J C, Cacoub P. [Antiphospholipid antibodies, antiphospholipid syndrome and viral infections] (Article in French). *Rev Med Interne* 2009;30:135-41. [https://doi.org/10.1016/j.revmed.2008.05.020] [PMID: 18926604]
76. Becker A C, Libhaber E, Sliwa K, Singh S, Stewart S, Tikly M, et al. Antiphospholipid antibodies in black south africans with hiv and acute coronary syndromes: prevalence and clinical correlates. *BMC Res Notes* 2011;4:379.
77. Petrovas C, Vlachoyiannopoulos P G, Kordossis T, Moutsopoulos H M. Anti-phospholipid antibodies in HIV infection and SLE with or without anti-phospholipid syndrome: comparisons of phospholipid specificity, avidity and reactivity with beta2-GPI. *J Autoimmun* 1999;13:347-55. [https://doi.org/10.1006/jaut.1999.0324] [PMID: 10550222]
78. Ndakotsu M A, Salawu L, Durosinmi M A. Lupus anticoagulant in Nigerian patients living with human immunodeficiency virus/acquired immunodeficiency syndrome. *J Microbiol Immunol Infect* 2009;42:69-73. [PMID: 19424561]
79. Iordache L, Launay O, Bouchaud O, Jeantils V, Goujard C, Boue F, et al. Autoimmune diseases in HIV-infected patients: 52 cases and literature review. *Autoimmun Rev* 2014;13:850-7. [https://doi.org/10.1016/j.autrev.2014.04.005] [PMID: 24747058]
80. Diaz J S, Octavio J G, Guerrero M L F. Antiphospholipid Syndrome and Acute HIV Infection. *Emerg Infect Dis* 2010;16:360-1. [https://doi.org/10.3201/eid1602.090728] [PMID: 20113589]
81. Shahnaz S, Parikh G, Opran A. Antiphospholipid antibody syndrome manifesting as a deep venous thrombosis and pulmonary embolism in a patient with HIV. *Am J Med Sci* 2004;327:231-2. [PMID: 15084920]
82. Ramos-Casals M, Cervera R, Lagrutta M, Medina F, Garcia-Carrasco M, de la Red G, et al. Clinical features related to antiphospholipid syndrome in patients with chronic viral infections (hepatitis C virus/HIV infection): description of 82 cases. *Clin Infect Dis* 2004;38:1009-16. [https://doi.org/10.1086/382537] [PMID: 15034835]
83. Leder A N, Flansbaum B, Zandman-Goddard G, Asherson R, Shoenfeld Y. Antiphospholipid syndrome induced by HIV. *Lupus* 2001;10:370-4. [https://doi.org/10.1191/096120301669209574] [PMID: 11403270]
84. Brown P, Crane L. Avascular necrosis of bone in patients with human immunodeficiency virus infection: report of 6 cases and review of the literature. *Clin Infect Dis* 2001;32:1221-6. [https://doi.org/10.1086/319745] [PMID: 11283813]